

#### **Clinical Case Study**

## **Speedboat Submucosal Dissection (SSD)**

# **Gastric POEM for Refractory Gastroparesis Using Speedboat Inject, Bringing Safety and Precision**

Dr. Mohan Ramchandani
Director of Interventional Endoscopy, AIG Hospitals, Hyderabad, India

### **Patient History**

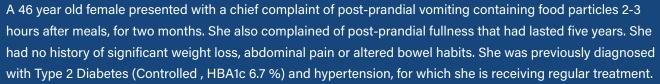

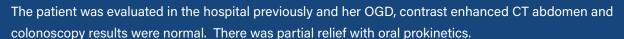

She recently underwent gastric emptying studies. A 99m Tc Sulphur colloid Solid gastric emptying study showed negligible emptying from the stomach into the intestine during Dynamic study. Significant retention of tracer was noted in the stomach at the end of the study. Emptying at 60 min was 4 %. She was diagnosed with gastroparesis and underwent Gastric POEM after informed consent.



The G-POEM procedure was performed using a therapeutic UGI endoscope (Fujinon) with a working channel diameter of 3.8 mm. A transparent hood was attached to the tip of the endoscope to enhance the submucosal view. In this case we used a Speedboat Inject; this is a multimodal device that includes a boat-shaped blade with front and lateral cutting edges, an insulated upper surface, and a protective hull. The device provides a one-to-one rotational feel and there is a 26 G injection needle allowing submucosal injection and irrigation. This Advanced Bipolar device uses radiofrequency energy for cutting (400 kHz and 35W) and Super High Frequency Microwave for coagulation (frequency 5.8 GHz, power setting 10W). A designated electrosurgical generator is required while using the CROMA Advanced Energy Platform.

G-POEM was performed in left lateral position under general



The G-POEM procedure was performed according to the following steps:

Mucosal Incision. After a submucosal injection of saline solution (a mixed solution of 100 ml saline, 1 ml indigo carmine).
 (b) A longitudinal mucosal incision (1.5 cm in length) was made 5 cm from the pylorus in the greater curvature of the stomach.
 The Speedboat device was tilted to an angle to provide a clean cut.

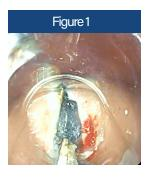

Mucosal Incision.

After submucosal injection, the mucosa was incised using the Speedboat device.



Creo Medical, the CM logo and Speedboat are trademarks of Creo Medical Limited. Certain names and marks are registered in the UK and other territories. All cited trademarks are the property of their respective owners.

© 2022 Creo Medical. All rights reserved.

anesthesia and tracheal intubation.

- 2. A submucosal tunnel was created from the mucosal entry to the pyloric ring. The Speedboat device was helpful in creating the tunnel as there was no collateral damage and precise delivery of energy ensured no mucosal burns or muscle breach during the procedure. The haemostasis could be achieved with microwave coagulation without the need of exchanging the device.
- 3. A full-thickness myotomy was performed from distal to proximal fashion, starting from the pyloric ring and extending 1.5 cm proximally in the gastric antrum. Again, the device was tilted vertically to achieve muscle incision.
- 4. After haemostasis, the mucosal entry was closed with metal clips. During the procedure, no mucosal injury occurred. Post-procedure, the patient was stable and symptomatically better.

Figure 4



Submucosal dissection with precoagulation of vessel using super high frequency energy



Completed submucosal dissection with separation of mucosal layer from the muscle layer. The hull of Speedboat is facing the muscle layer.

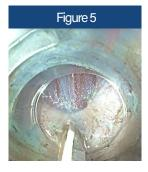

Myotomy was performed from the distal end to proximal

#### **Outcome**

- A) Technical success The procedure of endoscopic pyloromyotomy was successfully achieved with adequate relaxation of pylorus as assessed by endoscopy.
- B) Adverse events There were no intraprocedural complications such as bleeding or mucosal perforation. Delayed complications such as delayed bleeding or mucosal dehiscence were not noted.
- C) Post-operative clinical response There was significant improvement in symptoms with improvement of GCSI score
- D) Post-operative Gastric Emptying showed normalisation

## Conclusion

We demonstrated that a case of gastric peroral endoscopic myotomy can be successfully performed using advanced energy and the Speedboat Inject device. The use of this multi-functional device has many advantages including precise delivery of energy minimising collateral injury, and the reduction in the need for instrument exchanges for coagulation, therefore, reducing operative time significantly.

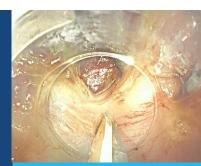

Completed myotomy of approximately 1.5 cm, releasing the spasm at pyloric channel.

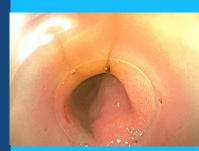

Completely relaxed pylorus after the myotomy

